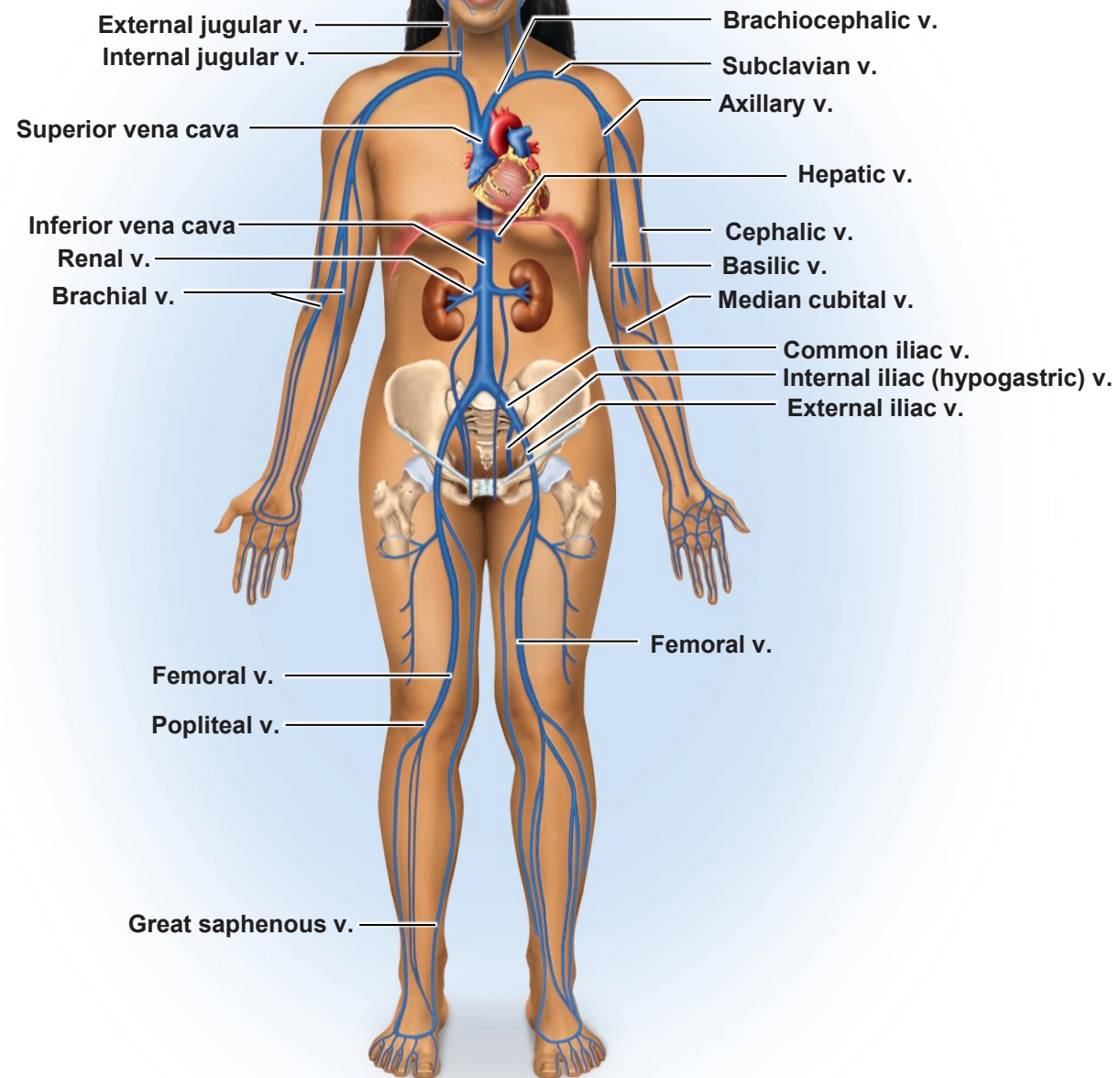
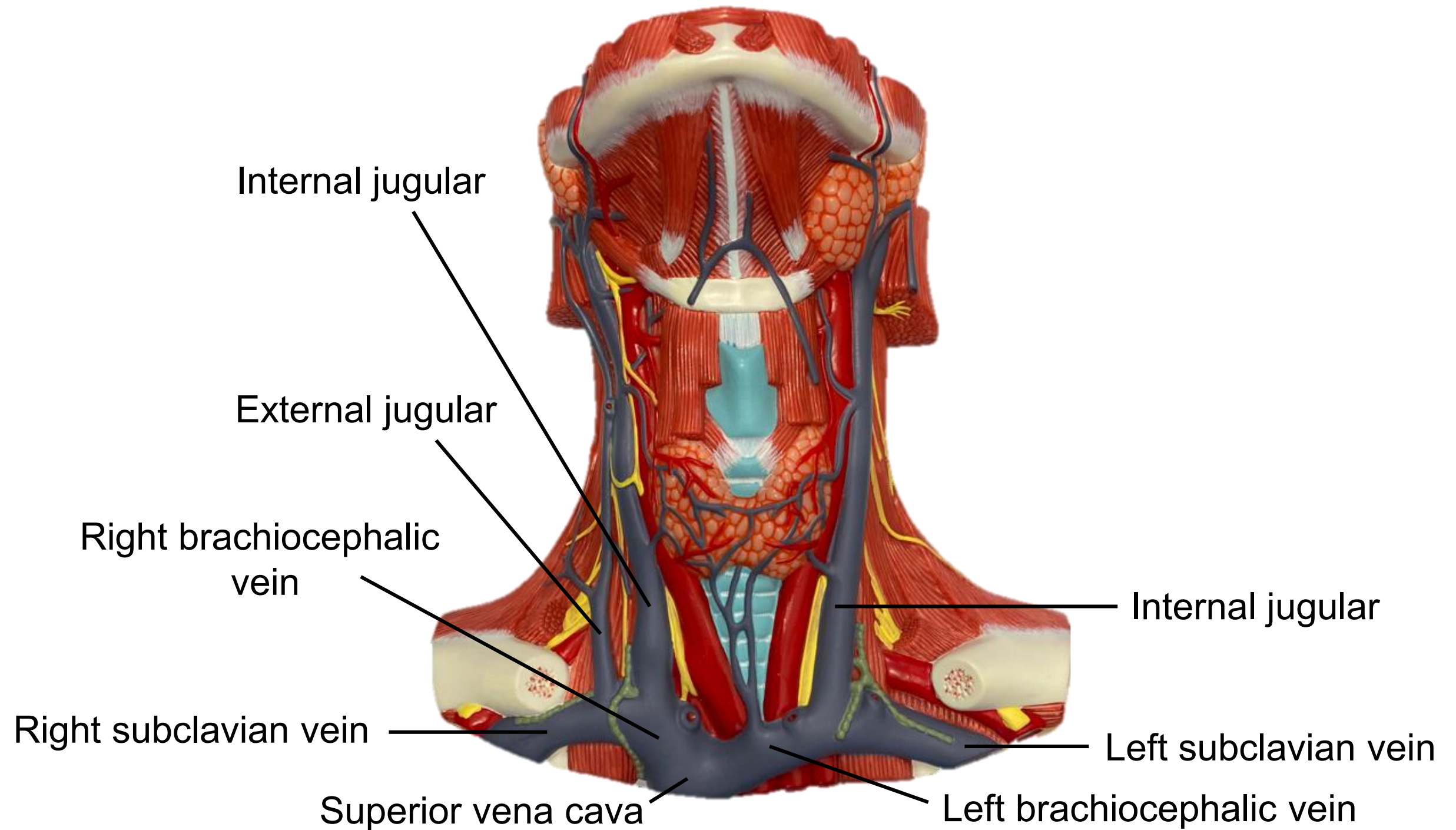
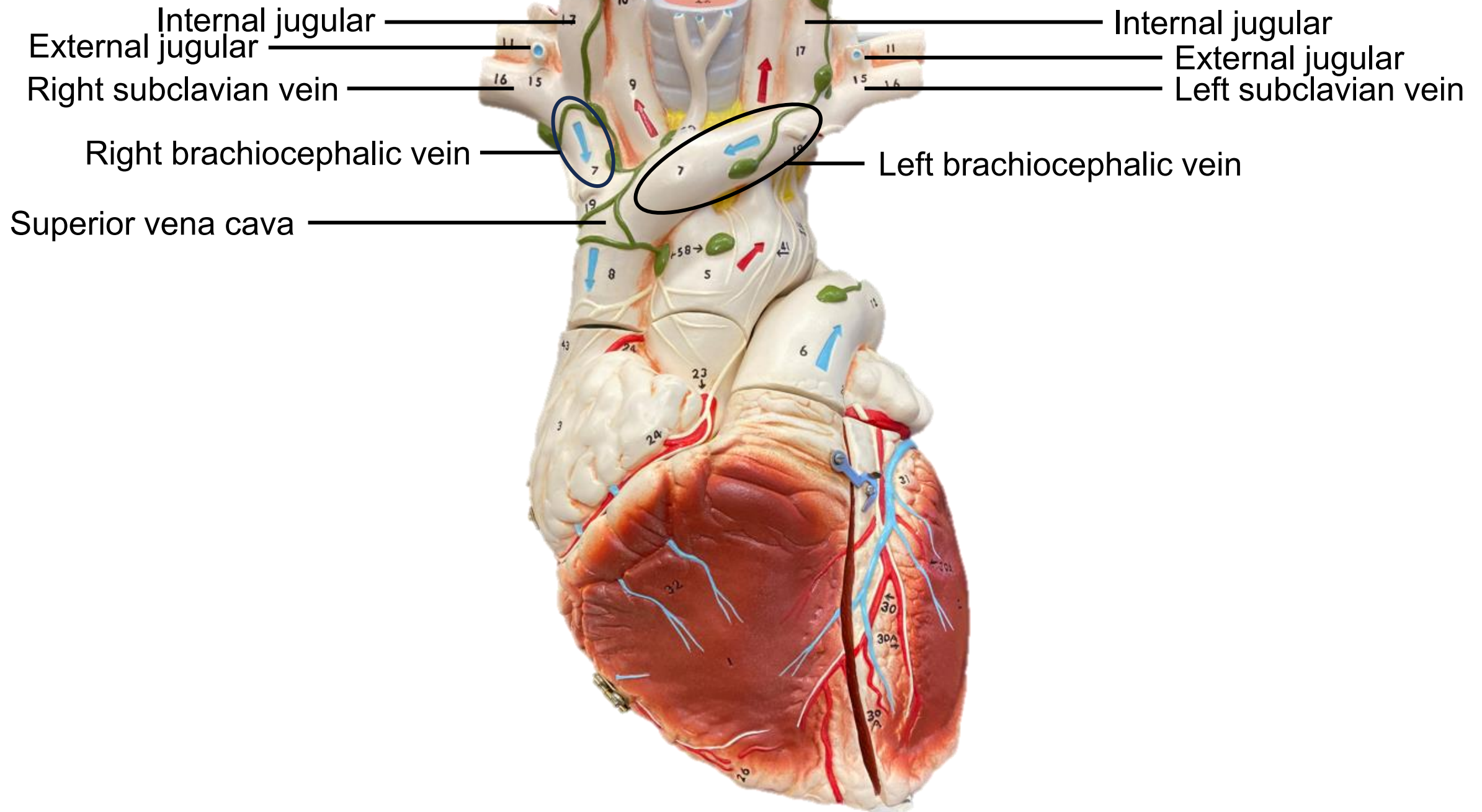








Left subclavian vein

Axillary vein

Brachial vein

Basilic vein

Cephalic vein

Brachial vein

Median cubital vein

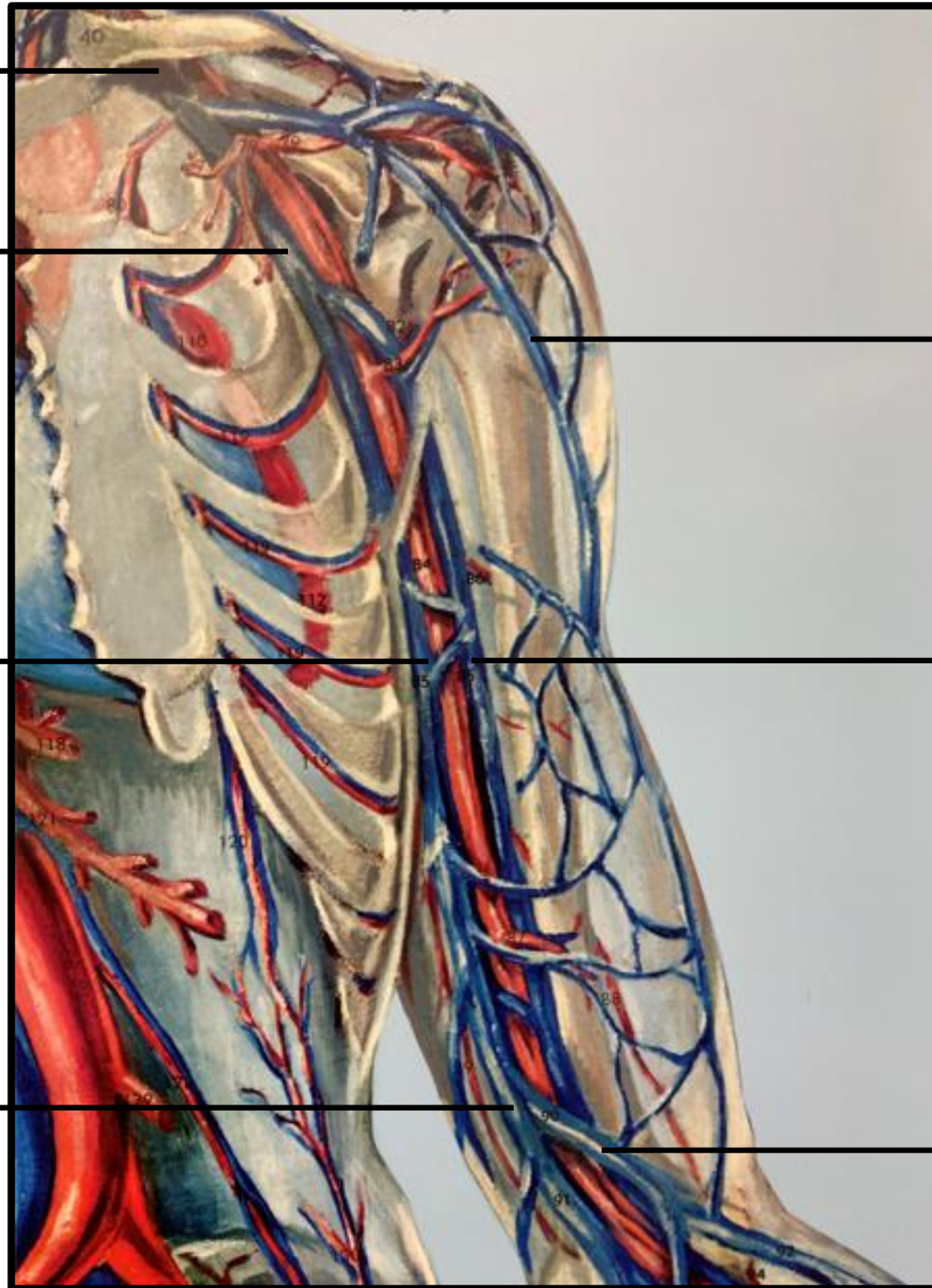

Axillary vein

Median cubital vein

Cephalic vein

Basilic vein





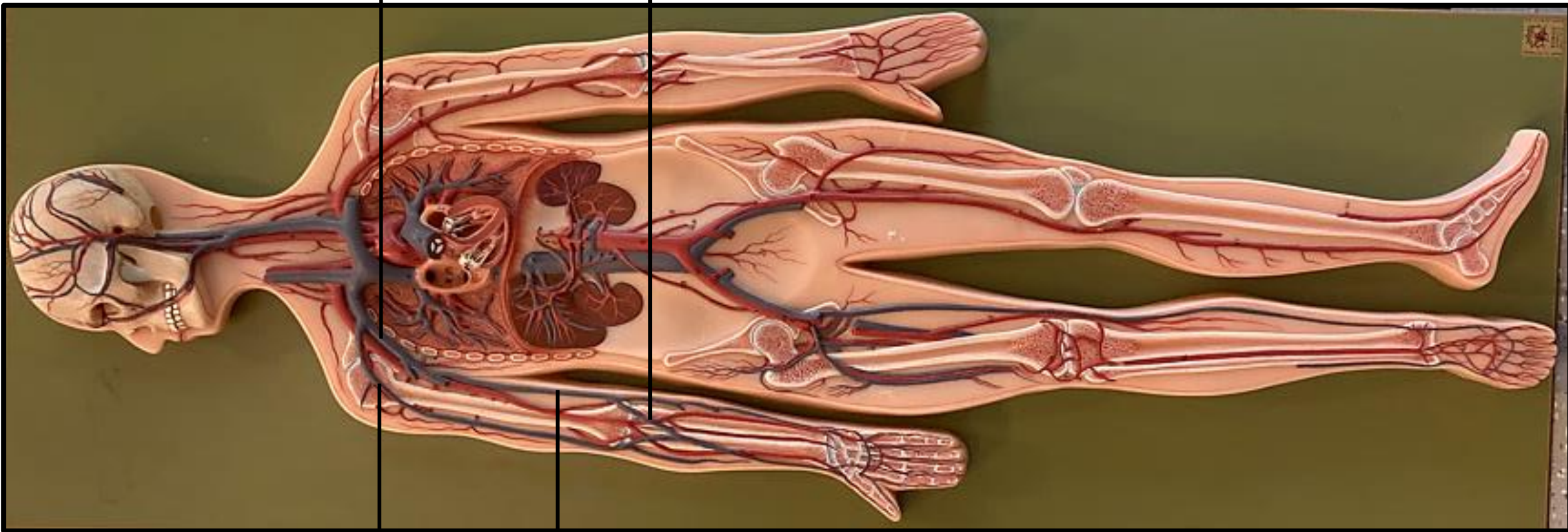

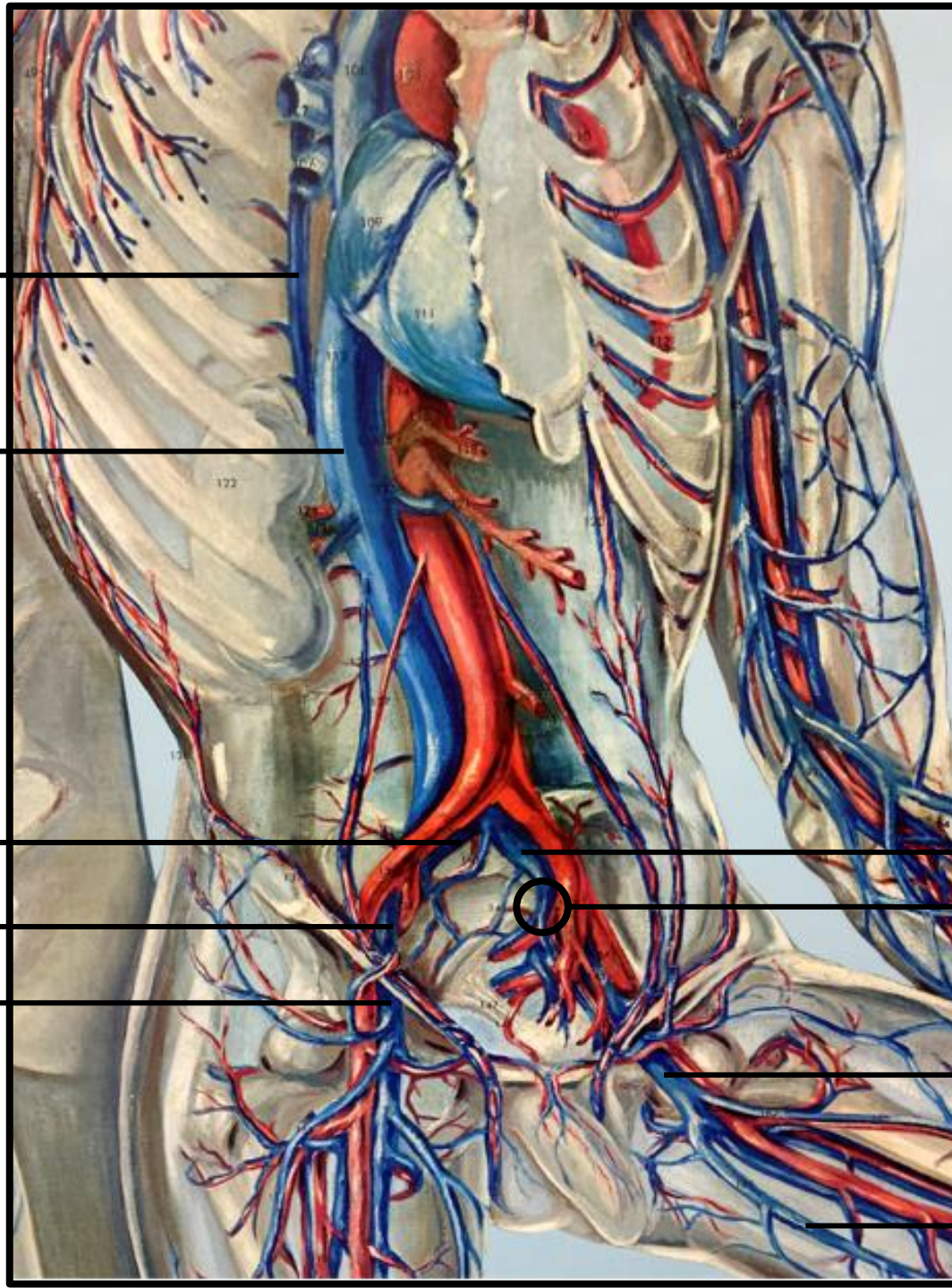

Azygos vein

Inferior vena cava

Right common iliac
vein

External iliac vein

Femoral vein

Left common iliac vein

Internal iliac (hypogastric) vein

Femoral vein

Great saphenous vein

Hepatic vein



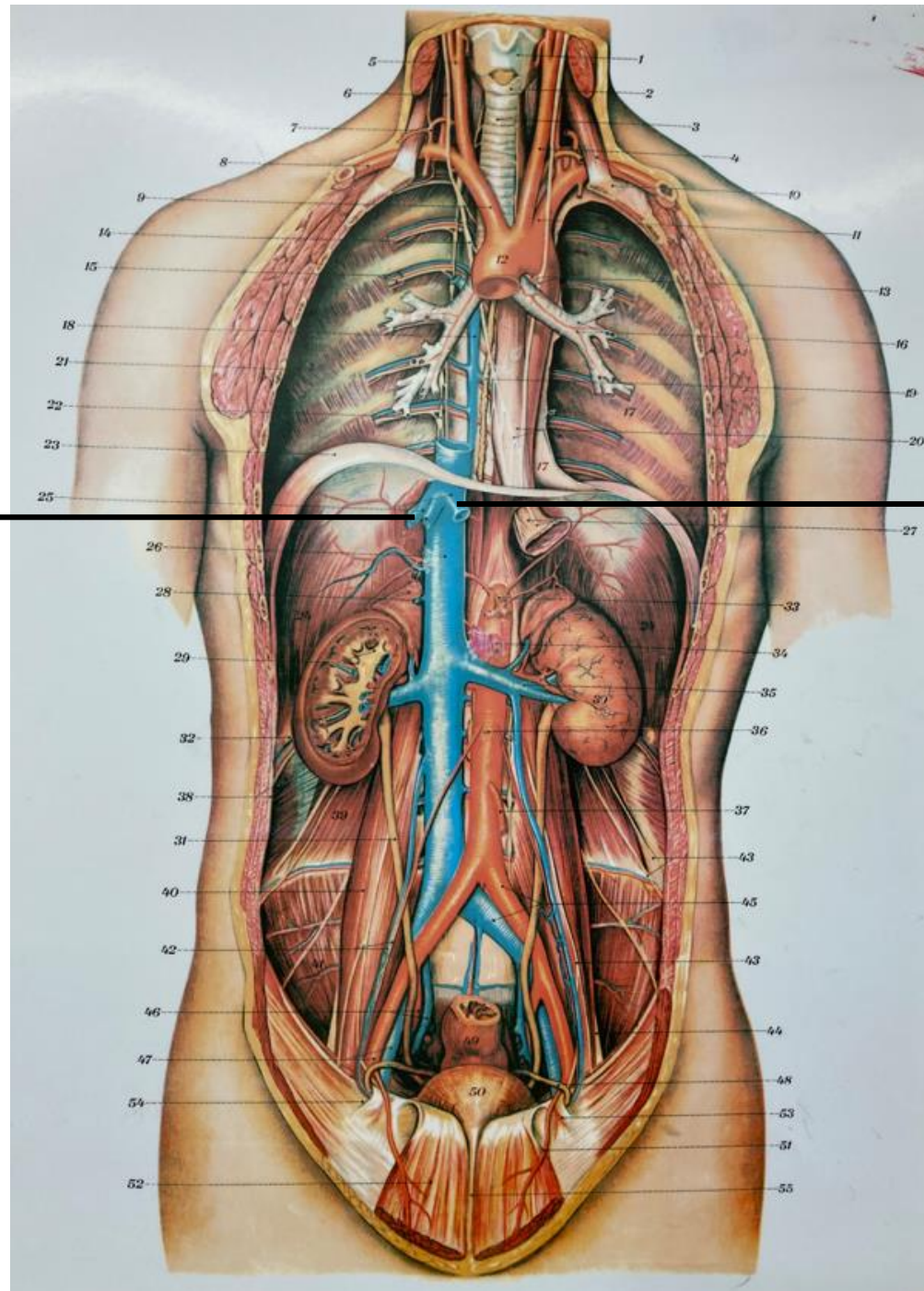

Hepatic vein



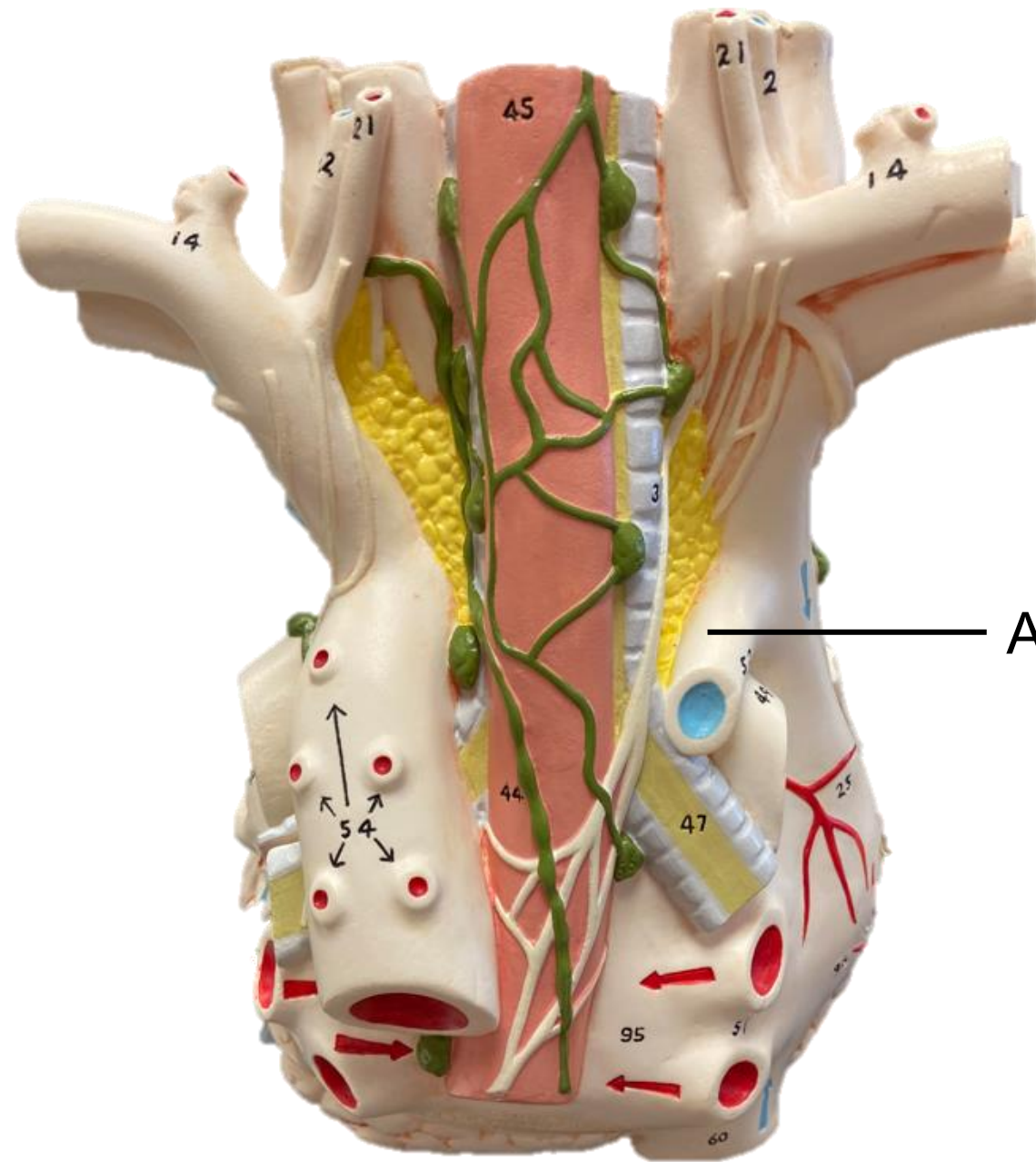

Azygos vein

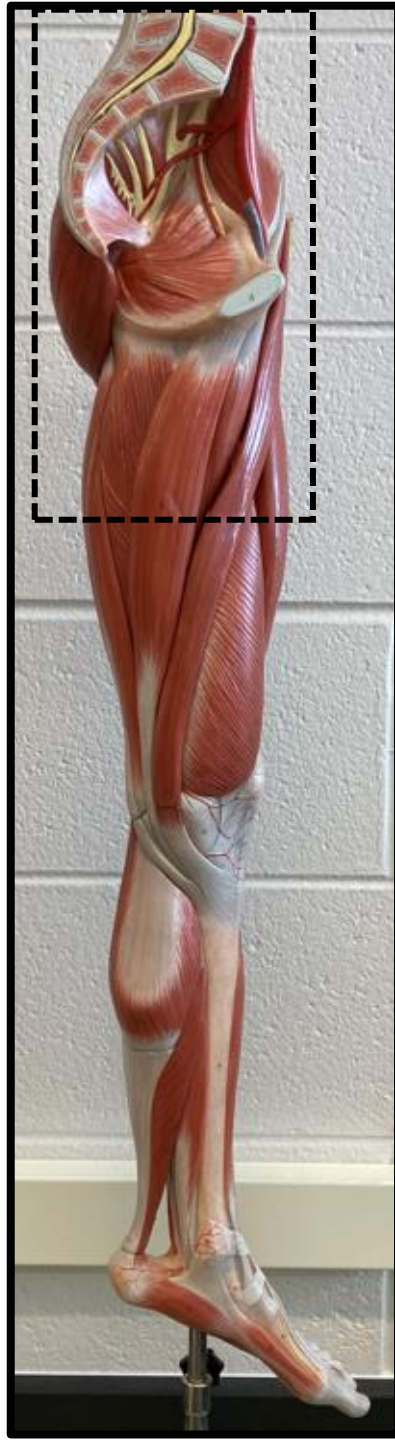

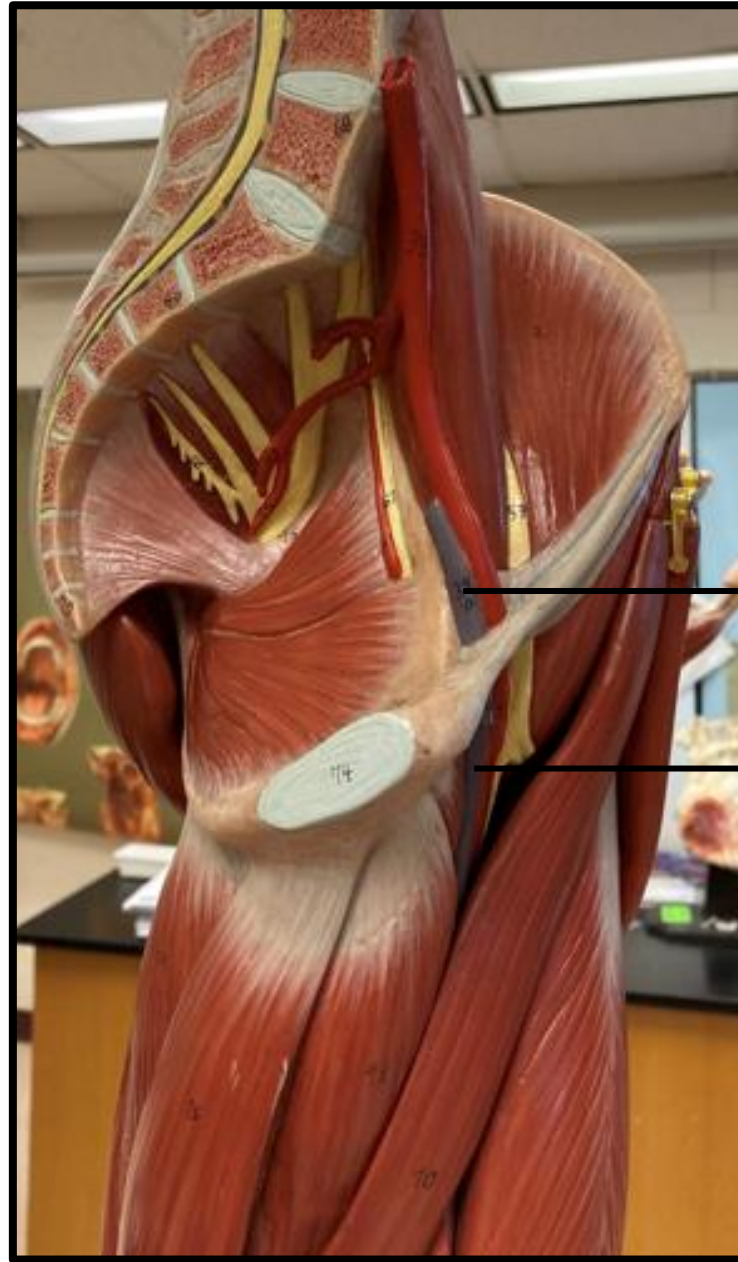

External iliac vein

Femoral vein

Popliteal vein





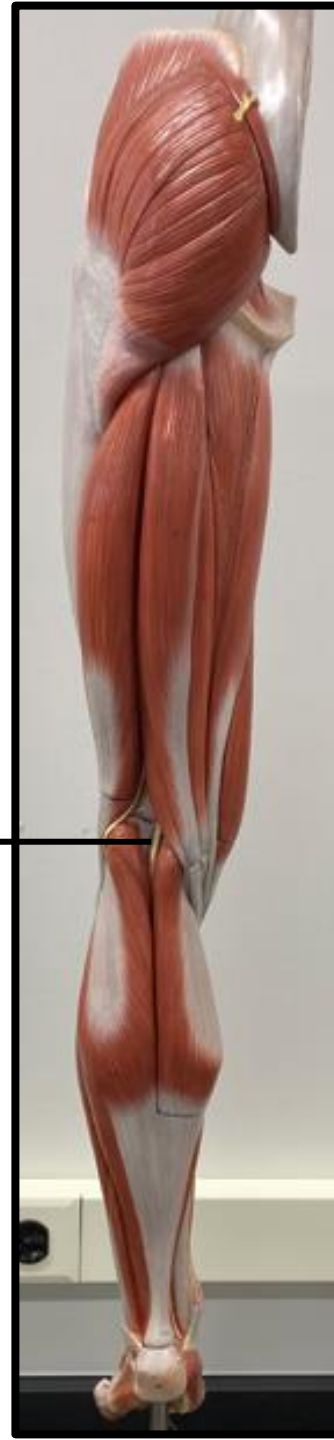

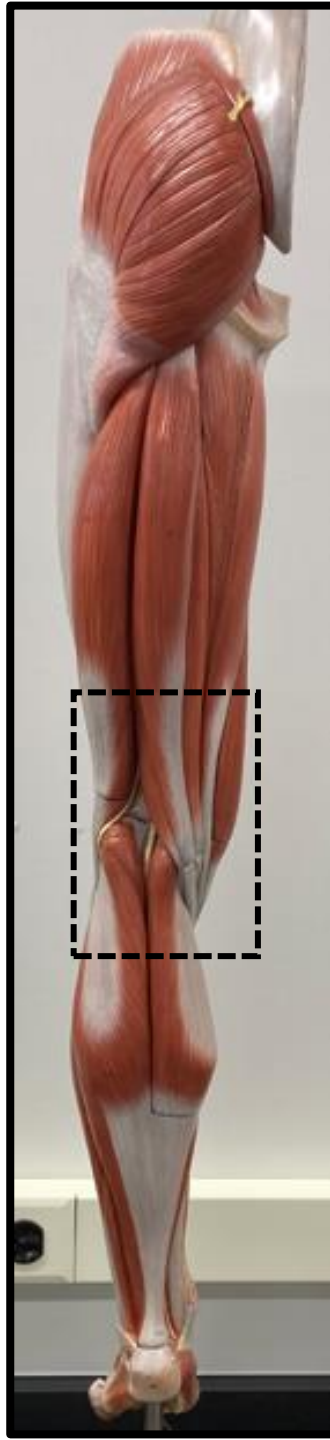

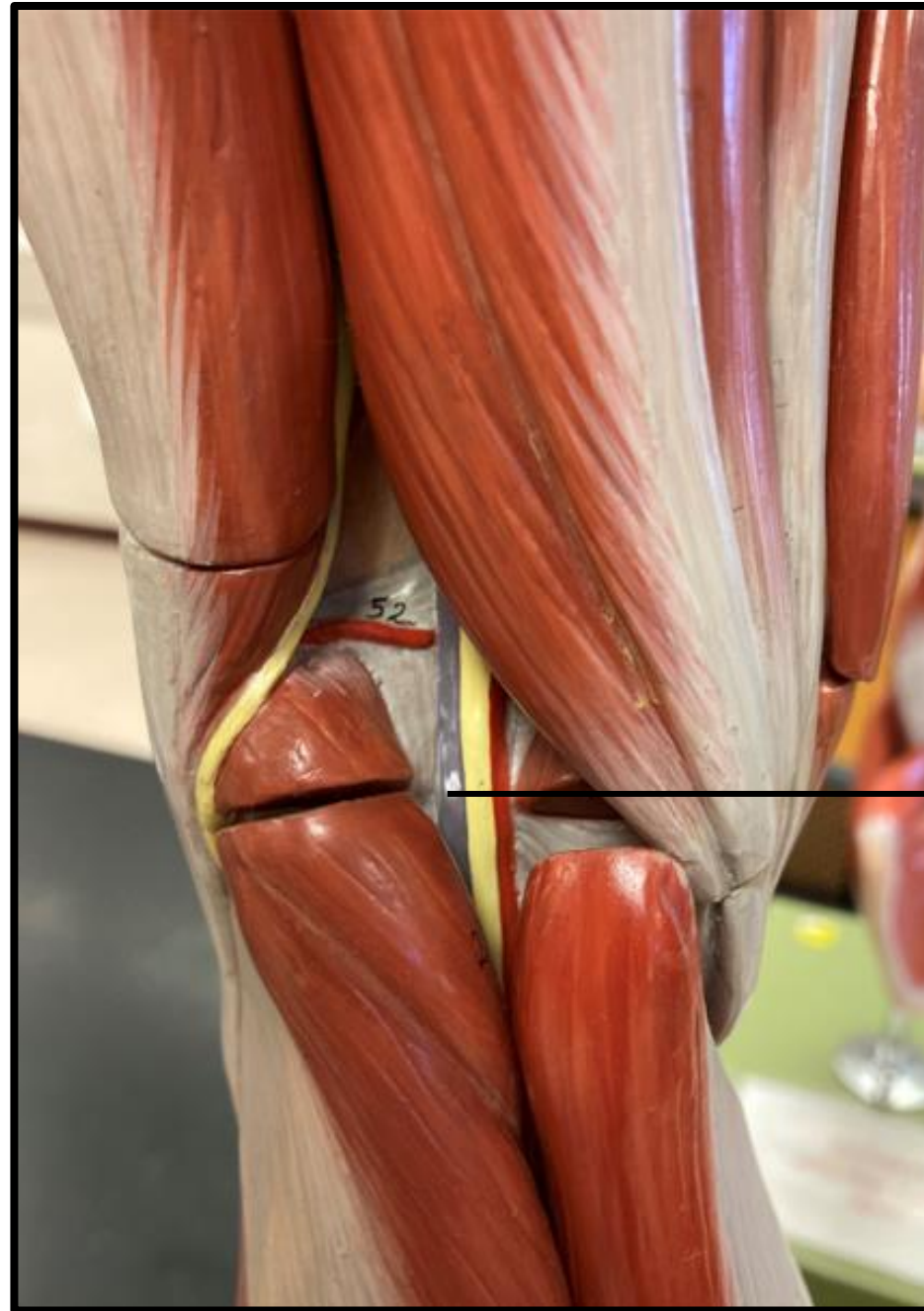

Popliteal vein

Renal vein



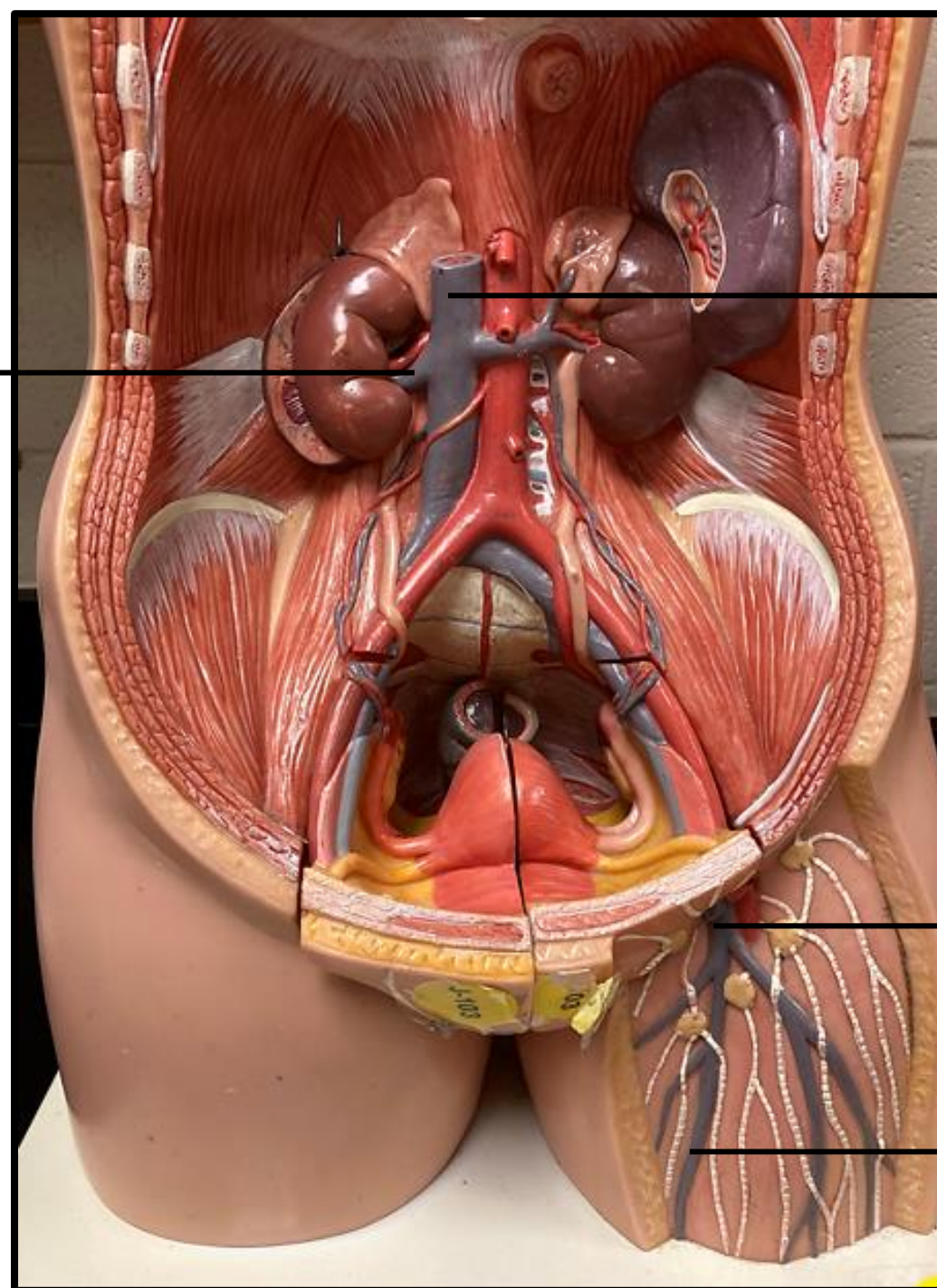

Inferior vena cava

Femoral vein

Great saphenous
vein

Inferior vena cava

Left common iliac vein

Internal iliac (hypogastric) vein



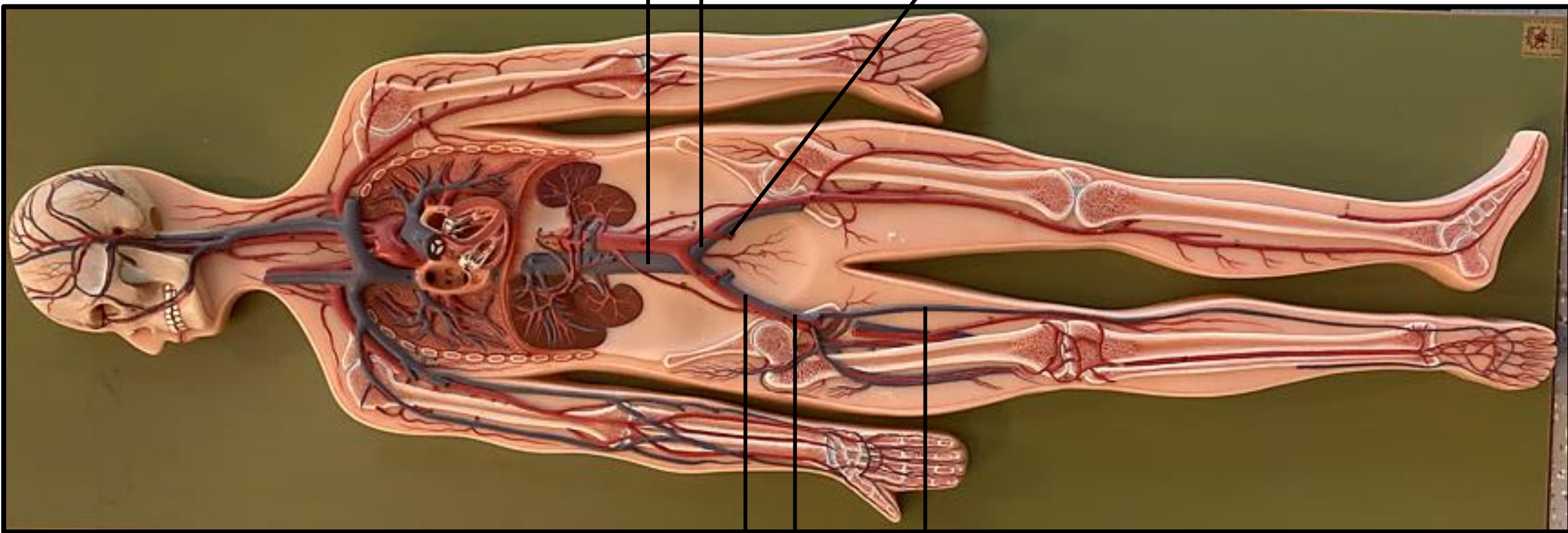

External iliac vein

Great saphenous vein

Femoral vein